Segmental Darier's disease postpartum and following tubal ligation

H. Tomková, L. Vaňková, L. Pock, and J. Šternberský

SUMMARY

Segmental Darier's disease is a rare clinical variant of autosomal dominant Darier's disease (keratosis follicularis) exhibiting eruptions in a unilateral arrangement following the lines of Blaschko. It occurs in approximately 10% of patients with Darier's disease. We report two cases of type 1 segmental Darier's disease that appeared a few months after childbirth; in one case, recurrence of the disease occurred after tubal ligation.

Introduction

Segmental Darier's disease is a rare clinical variant of autosomal dominant Darier's disease (keratosis follicularis) exhibiting eruptions in a unilateral arrangement following the lines of Blaschko. It occurs in approximately 10% of patients with Darier's disease (1). The localized, type 1 segmental disease is distinguished from type 2 disease by segmental lesions that are more pronounced and superimposed on the original, symmetrical involvement of Darier's disease.

We report two cases of type 1 segmental Darier's disease that appeared a few months after childbirth; in one case, recurrence of the disease occurred after tubal ligation.

A 39-year-old woman had a 2-month history of hyperkeratotic papules in a Blaschkoid pattern on the left abdomen and the lateral aspect of the left thigh

(Fig. 1). The rash appeared 7 months after undergoing tubal ligation. A skin biopsy showing acantholytic dyskeratosis confirmed the diagnosis of segmental Darier's disease (not shown).

She recalled having had exactly the same rash in the same location 5 years ago. That time it appeared about 5 months after giving birth to her fourth child and regressed within 4 months, as her medical records confirmed. Interestingly, the skin disease did not occur in previous postpartum intervals.

We treated her with topical mometasone furoate 0.1% ointment alternating with tretinoin 0.05% cream. The cutaneous lesions gradually resolved and she has been in remission ever since.

Case 2

A 31-year-old woman had a history of herpes simplex encephalitis, autoimmune thyroiditis, and chronic hepatopathy after prior EBV and CMV infection. Since giving birth to her first child she has suffered



Darier's disease, segmental Darier's disease, keratosis follicularis Case 1

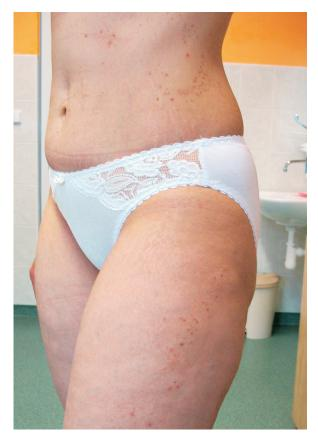

Figure 1. Hyperkeratotic and hyperpigmented papular lesions in a Blaschkoid pattern on the left abdomen and on the lateral aspect of the left thigh.

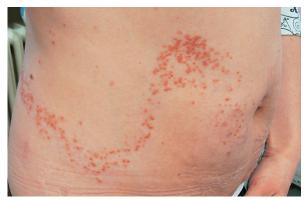

Figure 2a. Bizarre configuration of grouped hyperpigmented papules on the right abdomen.

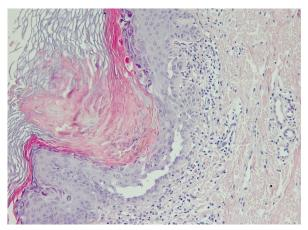

Figure 2b. Focal acantholytic dyskeratosis with prominent dyskeratosis (hematoxylin-eosin, original magnification ×200).

from intermittent headaches and has been taking antidepressants.

Her skin disease appeared 4 months after giving birth to her second child. On examination, a hyperpigmented and hyperkeratotic papular rash was found in a segmental arrangement on the right abdomen (Fig. 2a), flank, and right thigh. A skin biopsy was consistent with the diagnosis of segmental Darier's disease, as shown in Figure 2b.

Periods of improvement have been alternating with exacerbations. Patients with Darier's disease have an increased susceptibility to neuropsychiatric disorders (1). This patient, however, experienced this prior the onset of the disease. In both patients, the family history was negative and no contraceptives were taken.

Discussion

Darier's disease is caused by mutations in the AT-P2A2 gene, located on chromosome 12q23-24, en-

coding the sarco-endoplasmic reticulum Ca²⁺-ATPase type 2 isoform (SERCA2), which plays an important role in intracellular Ca²⁺ signaling. Postzygotic mosaicism has been proposed to underlie the development of segmental Darier's disease (2).

A recent study demonstrated an altered epidermal calcium gradient and abnormal ATP receptor expression in the epidermis of Darier's disease. It was speculated that this might promote a defect in differentiation, desmosomal disruption, and suprabasal acantholysis. Abnormal transition of keratin 14 to keratin 10 was demonstrated by the presence of suprabasal keratinocytes expressing both keratins; however, involucrin and transglutaminase I were normally expressed in the granular layer (3). Estrogen was shown to promote the formation of the epidermal Ca²⁺ gradient (4).

The onset of Darier's disease at puberty and changes in disease activity during menstruation, pregnancy, and menopause support the hypothesis that sex hormones may play a role in disease pathogenesis. Im-

provement of women's conditions with the use of oral contraceptives has been reported. The responsible hormone, however, has yet to be identified. Involvement of a rise in estrogens, progesterone, or follicle-stimulating hormone has been speculated (5). Laparoscopic tubal ligation increases follicular phase estradiol levels, which peak 3 months after the procedure and decline to the presterilization level by 12 months (6).

To our knowledge, the onset of segmental Darier's disease following childbirth or tubal ligation has not been reported yet. Although there was a gap of several months, it is not known whether their hormonal status during the postpartum period and after tubal ligation could have predisposed our patients to develop this rare disorder.

REFERENCES

- 1. Judge MR, McLean WHI, Munro CS. Disorders of keratinization. In: Burns T, Breathnach S, Cox N, Griffiths C, editors. Rook's textbook of dermatology, 7th ed. Malden: Blackwell Publishing, 2004. p. 34.1–111.
- 2. Sakuntabhai A, Dhitavat J, Burge S, Hovnanian A. Mosaicism for ATP2A2 mutations causes segmental Darier's disease. J Invest Dermatol. 2000 Dec;115(6):1144–7.
- 3. Leinonen PT, Hägg PM, Peltonen S, Jouhilanti EM, Melkko J, Korkiamäki T, Oikarinen A, Peltonen J. Reevaluation of the normal epidermal calcium gradient, and analysis of calcium levels and ATP receptors in Hailey-Hailey and Darier epidermis. J Invest Dermatol. 2009 Jun;129(6):1379–87.
- 4. Williams ML, Hanley K, Elias PM, Feingold KR. Ontogeny of the epidermal permeability barrier. J Investig Dermatol Symp Proc. 1998 Aug;3(2):75–9.
- 5. Oostenbrink JH, Cohen EB, Steijlen PM, van de Kerkhof PC. Oral contraceptives in the treatment of Darier-White disease a case report and review of the literature. Clin Exp Dermatol. 1996 Nov;21(6):442–4. Review.
- 6. Timonen S, Tuominen J, Irjala K, Mäenpää J. Ovarian function and regulation of the hypothalamic-pituitary-ovarian axis after tubal sterilization. J Reprod Med. 2002 Feb;47(2):131–6.

A U T H O R S ' A D D R E S S E S

Hana Tomková MD, PhD, Department of Dermatology, Tomáš Baťa Regional Hospital, Havlíčkovo nábřeží 600, 762 75 Zlín, Czech Republic, E-mail: tomkova@bnzlin.cz

Ludmila Vaňková, MD, same address Jan Šternberský, MD, same address

Lumír Pock, MD, Histopathology Laboratory, Prague, Czech Republic